Effects of electroconvulsive therapy on metabolites in the brain - a prospective case-control study

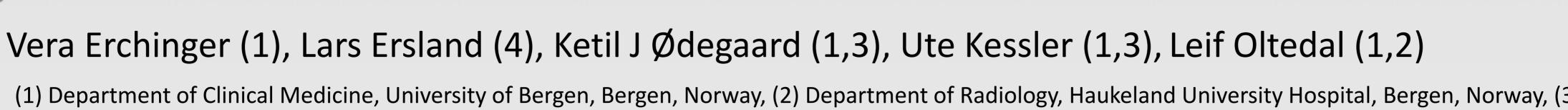

(1) Department of Clinical Medicine, University of Bergen, Bergen, Norway, (2) Department of Radiology, Haukeland University Hospital, Bergen, Norway, (3) Division of Psychiatry, Haukeland University Hospital, Bergen, Norway, (4) Department of Clinical Engineering, Haukeland University Hospital, Bergen, Norway

Introduction

- Electroconvulsive therapy, ECT, is by many clinicians regarded as the most effective acute treatment of major depression¹
- We lack a good understanding of what ECT does to the brain and how it alleviates depression
- The study is part of a larger,

Figure 1

Figure 2

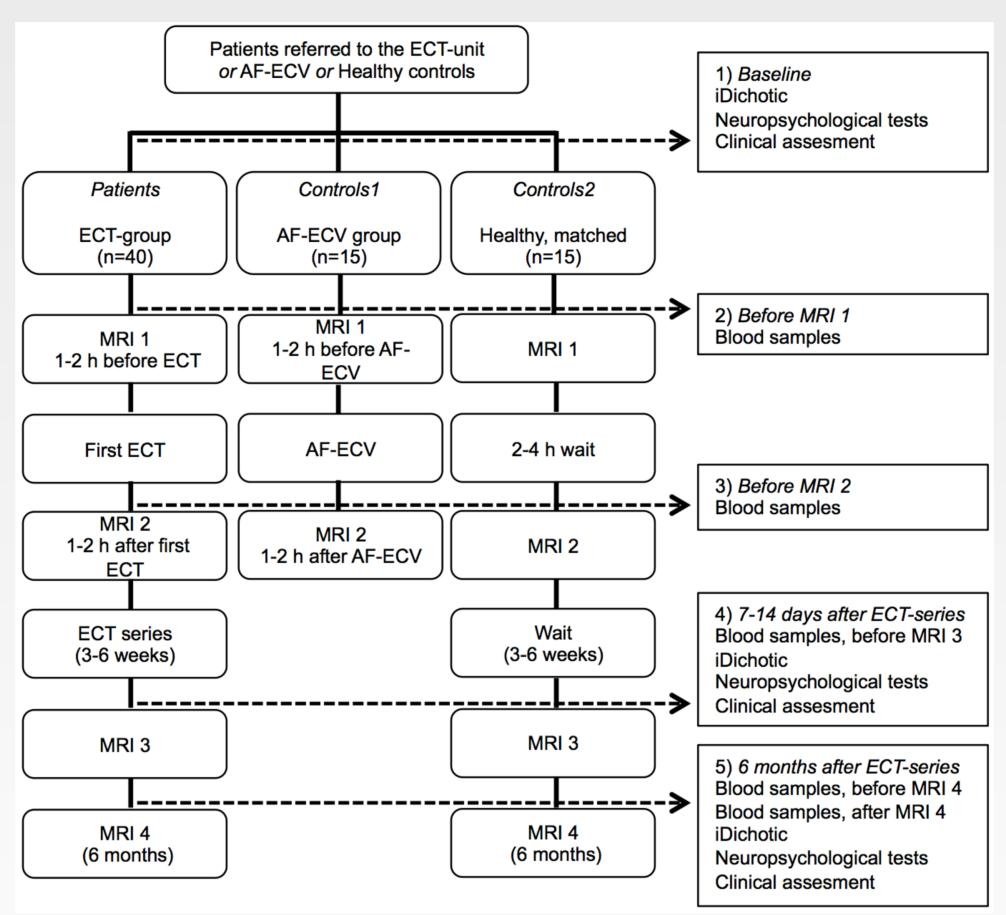

Preliminary results

- All patients except one improved. Mean MADRS-score before treatment: 33,5 ± 10,5 and 16,3 ±16,7 after treatment
- There were decreases in the concentrations of Glutamate, Glycerylphosphorylcholine (GPC) and Myo-inositol (ml), none of which were significant
- There was a significant decrease (≈10%,

multidisciplinary, ongoing project investigating mechanisms of action of ECT

 ECT's effects on metabolites in the human brain will be characterized by use of Proton Magnetic Resonance Spectroscopy (H-MRS)

Study Design

- An outline of the study design is shown in figure 1
- So far 15 patients suffering from major depression (five men; age 25-78) and 6 healthy controls (group 2) have been included in the study
- Healthy controls are matched on factors age and sex
- Control group 1 will start in October 2015

Flow chart of the multidisciplinary project that the study is part of. The illustration is adapted from³.

LCModel (Version 6.3-1H) Copyright: S.W. Provencher. Ref.: Magn. Reson. Med. 30:672-679 (1993). 10-August-2015 15:12

p=0,02) in the concentration of Nacetylaspartate (NAA) between the first MR session (before treatment) and third MR session (after treatment)

Discussion & Conclusion

- Results are preliminary and the number of patients limited
- So far, the control group is too small for comparison
- However, NAA was reduced after treatment
- Previous studies show conflicting results^{4,5}
- NAA is the second most concentrated substance in the brain and thought to be predominantly present in neuronal cell bodies and neurites
- Reduction in the level of NAA has been consistently shown in studies of diseases that involve loss of neurons and axons⁶

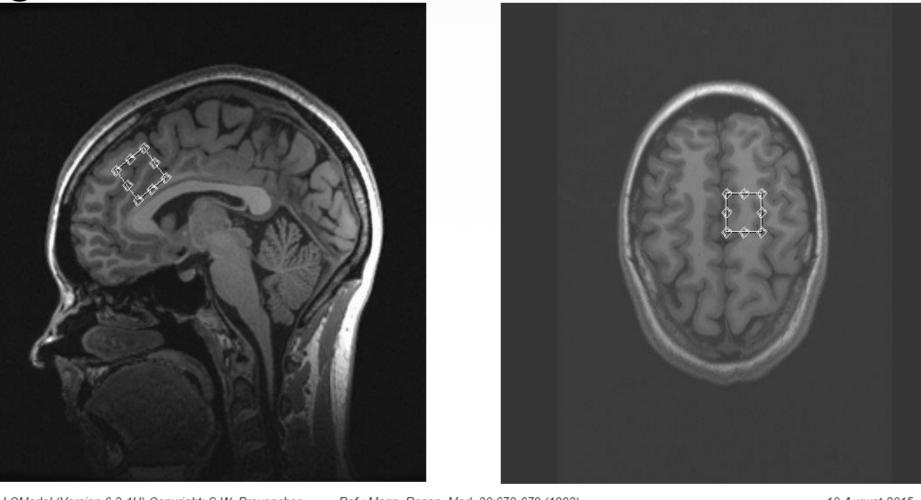

Methods

- All patients were treated with right upper unilateral brief pulse (0.5 ms) ECT
- Imaging performed by: 3T GE Signa HDxT MR, 8 channel head coil or 3T GE Discovery 750 MR, 32 channel head coil
- For H-MRS single-voxel point resolved spectroscopy, SV PRESS is used
- The SV PRESS voxel measures 2x2x2 cm³ and placement alternates between the right and left anterior cingulate cortex (ACC) for every new patient
- LCModel Software² is used for data-analysis

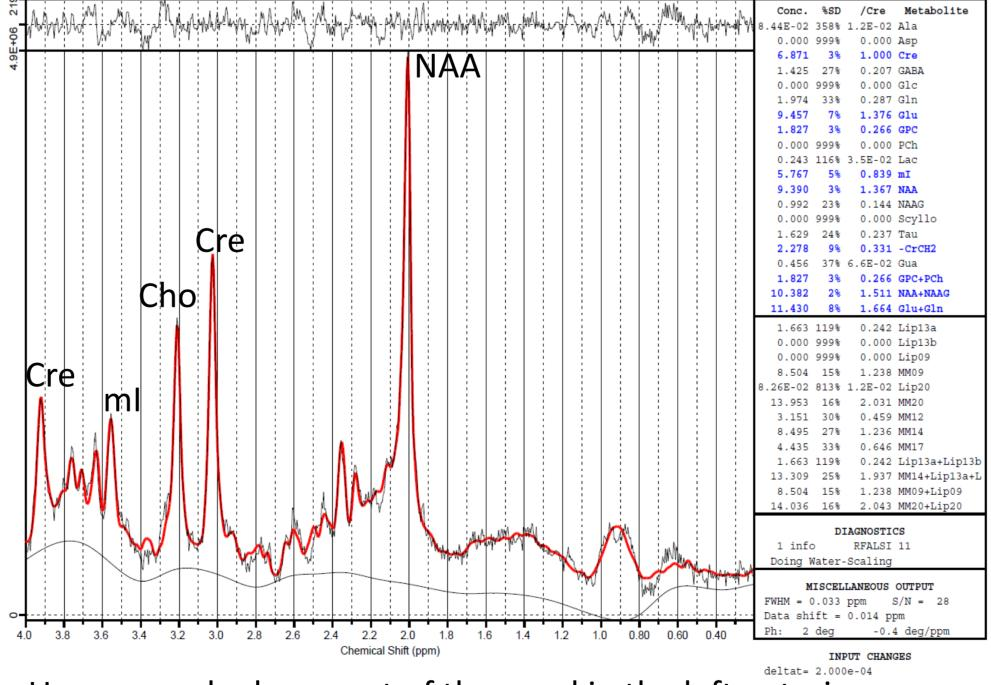

Upper panel: placement of the voxel in the left anterior cingulate cortex. Lower panel: a typical H-MRS spectrum, peaks of relevant metabolites are named.

Acquisition parameters: TE/TR/NS=35/1500/128 TA=3:48

 Although the exact function of NAA is unknown, the reduction of NAA seen after
ECT may suggest neuronal loss or decreased neuronal integrity

References

1. Carney S, Cowen P, Dearness K, Eastaugh J. (2003). Efficacy and safety of electroconvulsive therapy in depressive dissorders: a systematic review and metaanalysis. *Lancet.* **631**:799-808 2. Provencher S. (1993). Estimation of metabolite concentrations from localized in vivo NMR spectra. *Magn Reson Med.* **30**:672

3. Oltedal L, Kessler U, Ersland L, Grüner R, Andreassen OA, Haavik J, Hoff PI, Hammar Å, Dale AM, Hugdahl K, Oedegaard KJ. (2015). Effects of ECT in treatment of depression: study protocol for a prospective neuroradiological study of acute and longitudinal effects on brain structure and function. *BMC Psychiatry.* **15**:94

4. Zhang J,Narr K, Woods R, Philips O, Alger J, Espinoza R. (2013).Glutamate normalization with ECT treatment response in major depression. *Mol Psychiatry.* **18**(3):268-270

5. Merkl A, Schubert F, Quante A, Luborzewski A, Brakemeier EL, Grimm S, Heuser I, Bajbouj M. (2011). Abnormal Cingulate and Prefrontal Cortical Neurochemistry in Major Depression After Electronconvulsive Therapy.*Biol psychiatry.* **69**(8):772-9

6. Stagg CJ,Rothman DL. (2014). Magnetic resonance spectroscopy – tools for neuroscience and emerging clinical applications. *Academic Press*